

PRAVEESH - 5415/26

**DIAGNOSIS - RADIX ENTOMOLARIS WITH CHRONIC IRREVERSIBLE
PULPITIS**

TREATMENT PLAN - ROOT CANAL TREATMENT OF 46

PRE OP



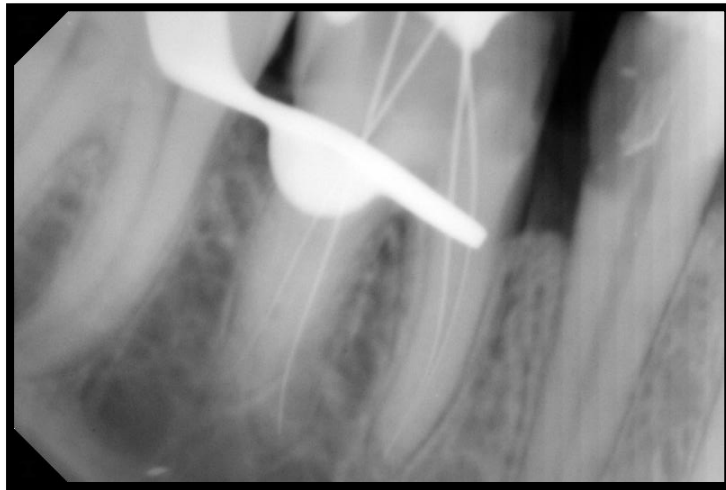

POST OP



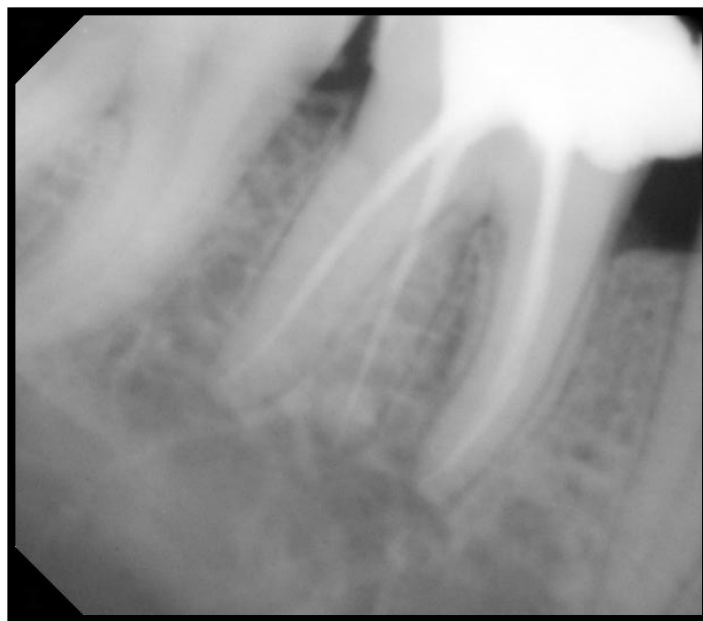

ASINAR - 15507/25

DIAGNOSIS- PERIAPICAL CYST 12 13 REGION

**TREATMENT PLAN - ROOT CANAL TREATMENT FOLLOWED BY
PERIAPICAL SURGERY AND RETROGRADE FILL WITH MTA**

PRE OP



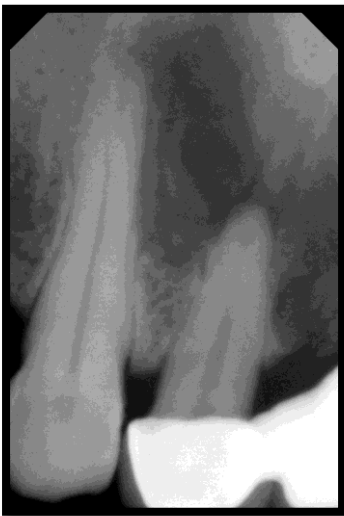

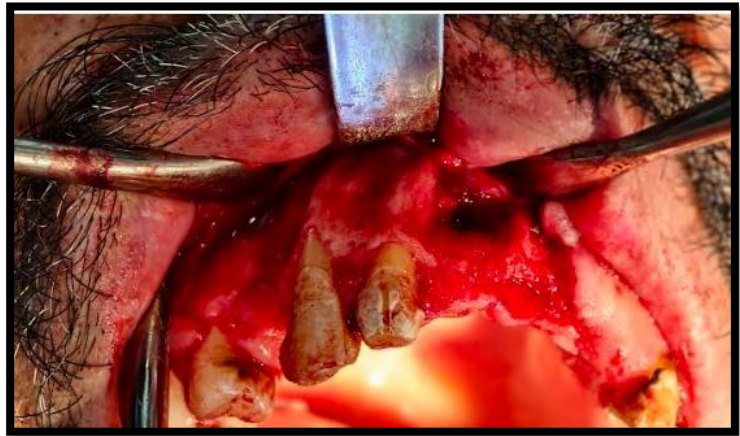

HEALING LESION –REVIEW AFTER 1 YEAR



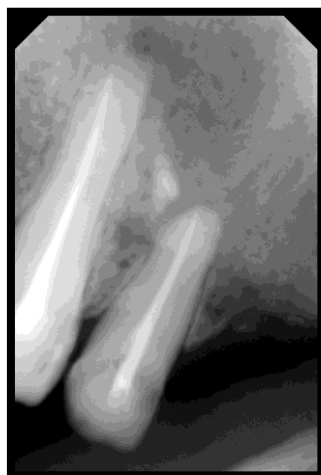

DEVI - 19601/26

DIAGNOSIS - ELLIS CLASS IV FRACTURE ON 11

**TREATMENT PLAN - ROOT CANAL TREATMENT FOLLOWED BY CAST POST AND
CORE ON 11**

OBTURATION



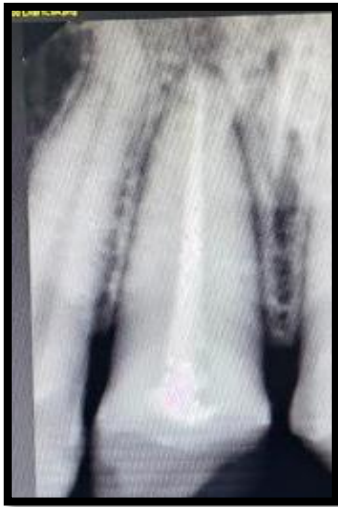

WAX PATTERN



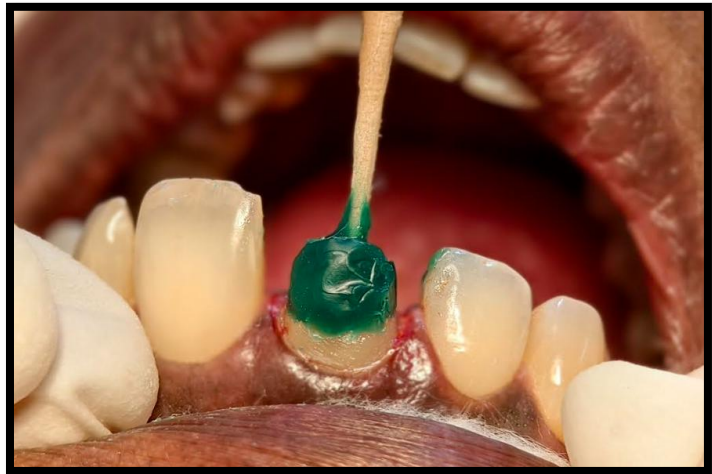

POST AND CORE FOLLOWED BY CROWN



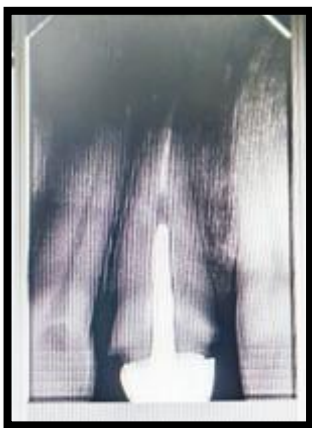

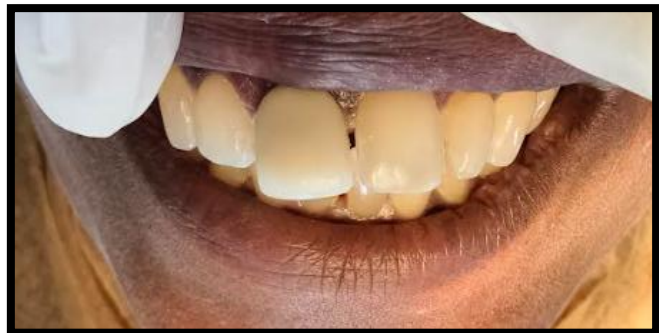

DILSATH - 27262/24

DIAGNOSIS – CHRONIC IRREVERSIBLE PULPITIS WITH PERIAPICAL LESIONS

TREATMENT PLAN - FULL-MOUTH ENDODONTIC REHABILITATION AND PRF
ASSISTED APICECTOMY

RCT'S on 27,35,47 and RERCT'S on 24,44,& 45

PRE OP



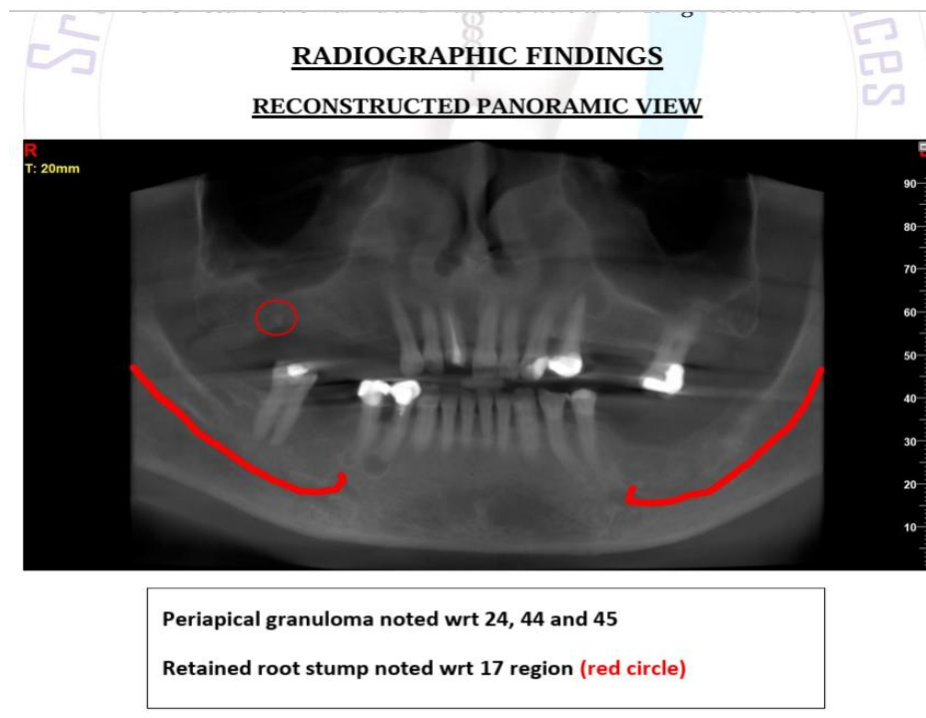

POST OP

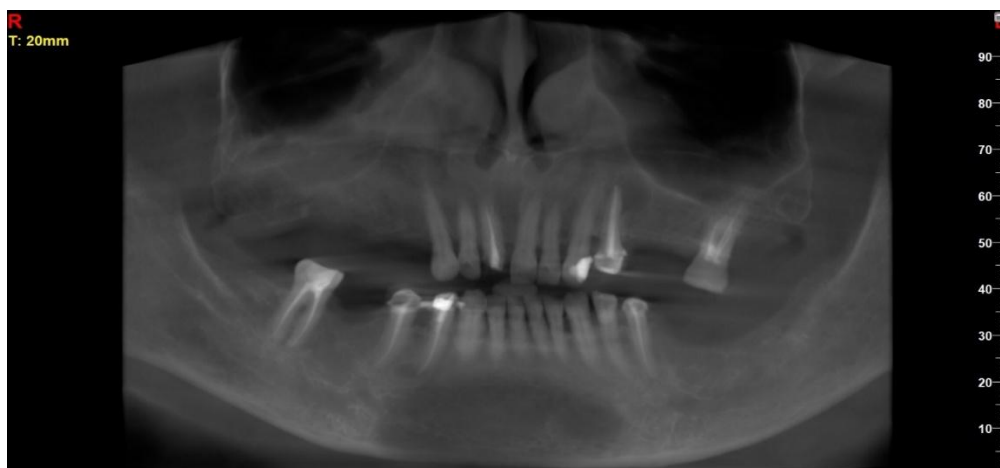

JITHEESH - 259/26

DIAGNOSIS – CHRONIC IRREVERSIBLE PULPITIS WITH PERIAPICAL CYST

TREATMENT PLAN - NON-SURGICAL ENDODONTIC MANAGEMENT OF PERIAPICAL CYST

PRE OP



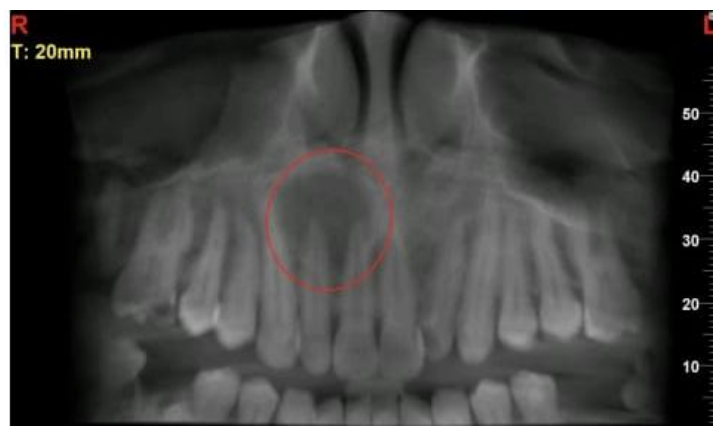

POST OP



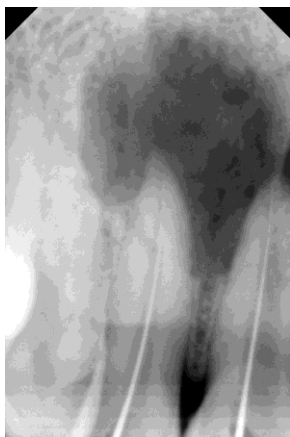

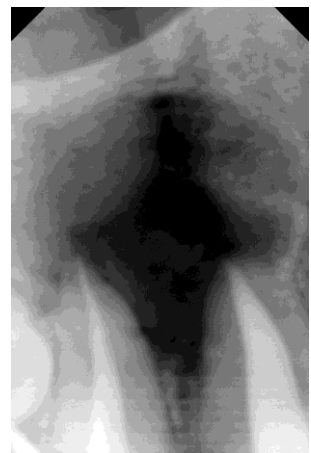

AYISHA DANA - 19690/26

**ENDODONTIC MANAGEMENT OF A MAXILLIARY PREMOLAR WITH
T SHAPED CANAL MORTPHOLOGY**

PRE OP



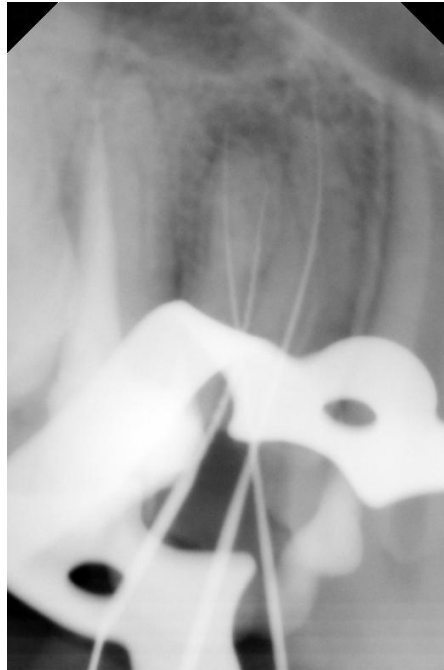

POST OP



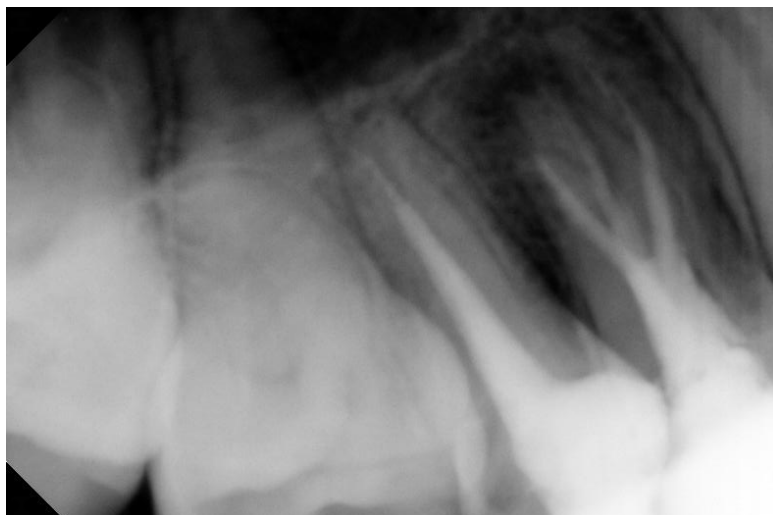

MURALI - 8919/26

MANAGEMENT OF VERTUCCI TYPE V(1-2) CANAL CONFIGURATION

PRE OP



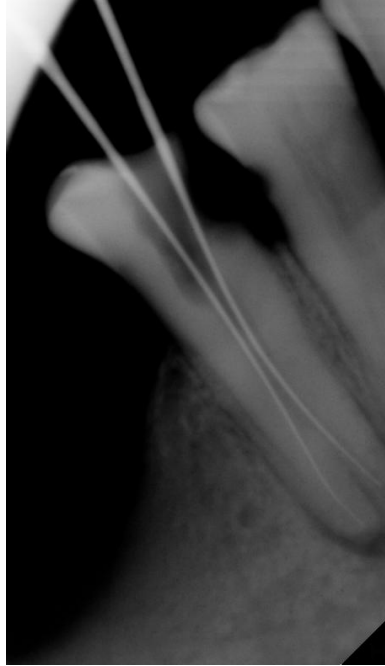

POST OP



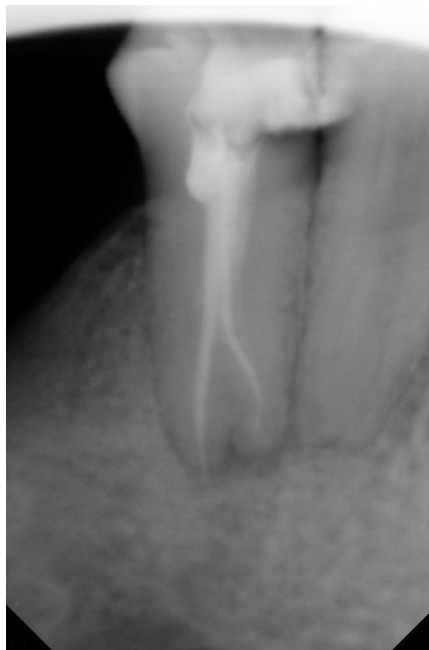

MUHAMMED SHEBIL - 30002/25

NON-SURGICAL ENDODONTIC MANAGEMENT OF PERIAPICAL CYST

PRE OP



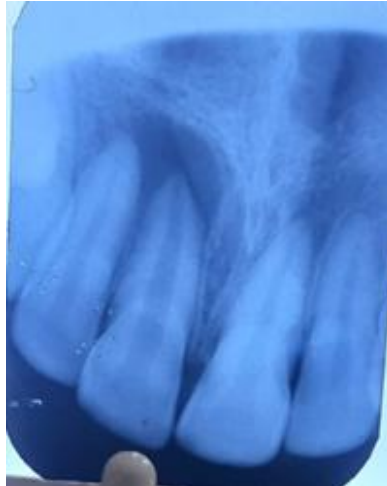

POST OP

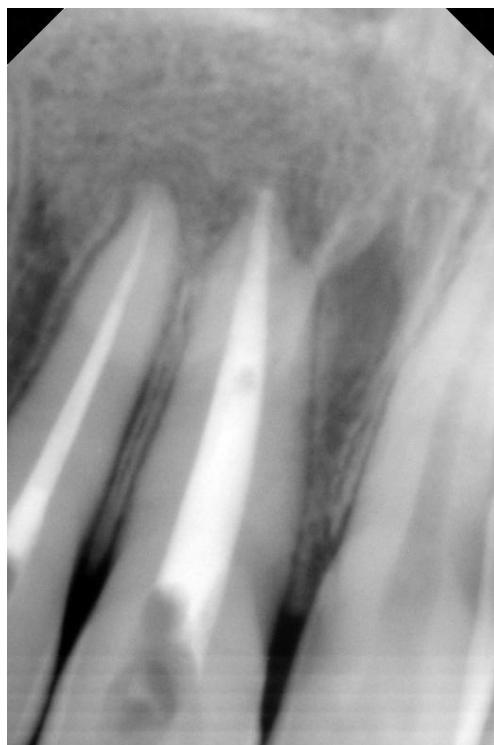

SATHEESH KUMAR – 762/23

DIAGNOSIS – OVERHANGING RESTORATION

**TREATMENT PLAN – RE-RESTORATION WITH COMPOSITE USING
SNOW PLOUGH TECHNIQUE**

PRE OP



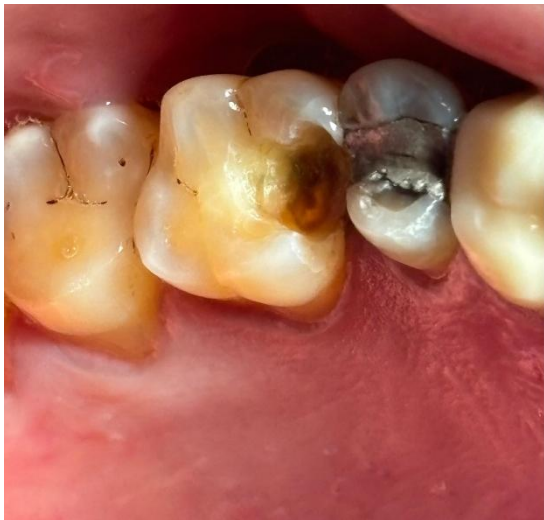

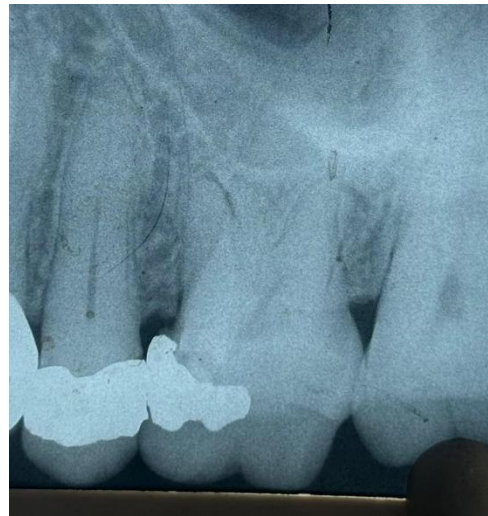

POST OP



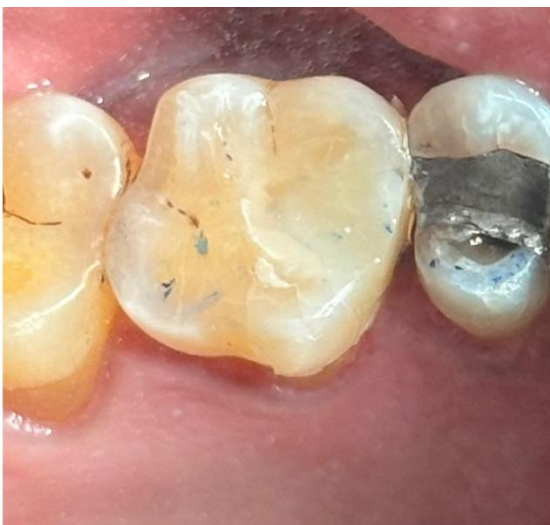

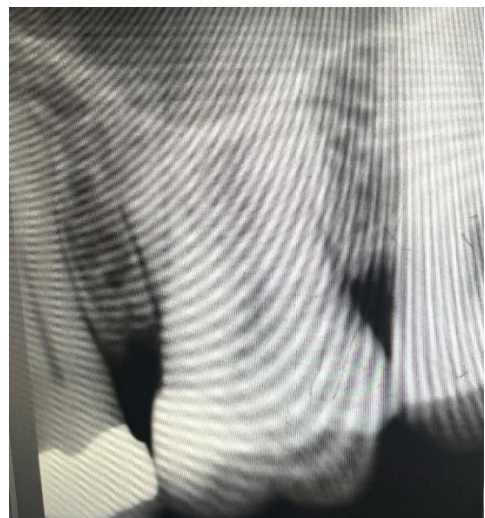

NIDHA – 24698/26

DIAGNOSIS – BLACK TRIANGLE BETWEEN 11 AND 21

TREATMENT PLAN - BLACK TRIANGLE CLOSURE WITH COMPOSITE

PRE OP



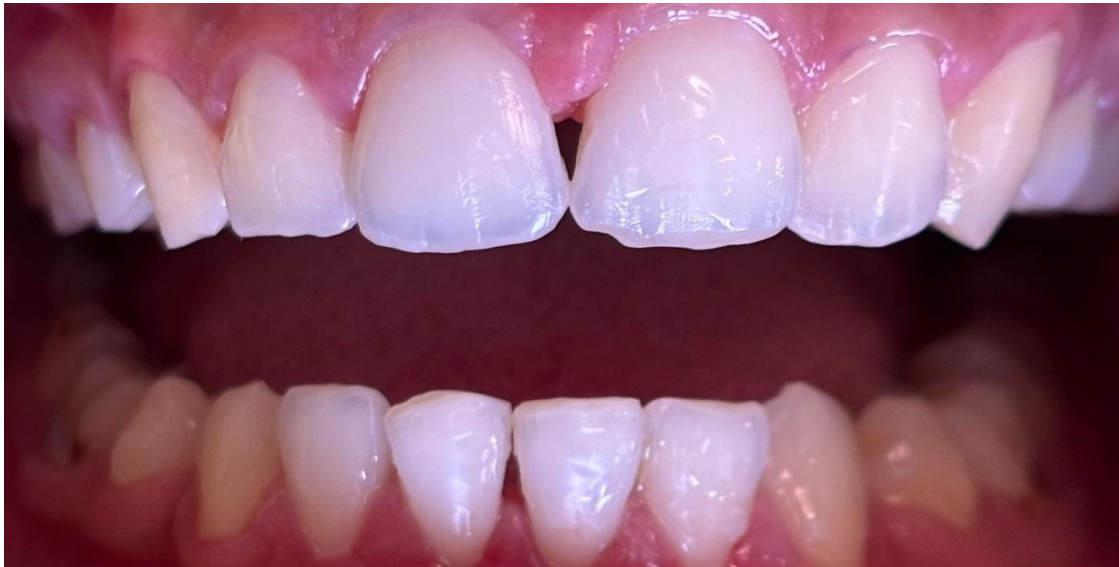

POST OP



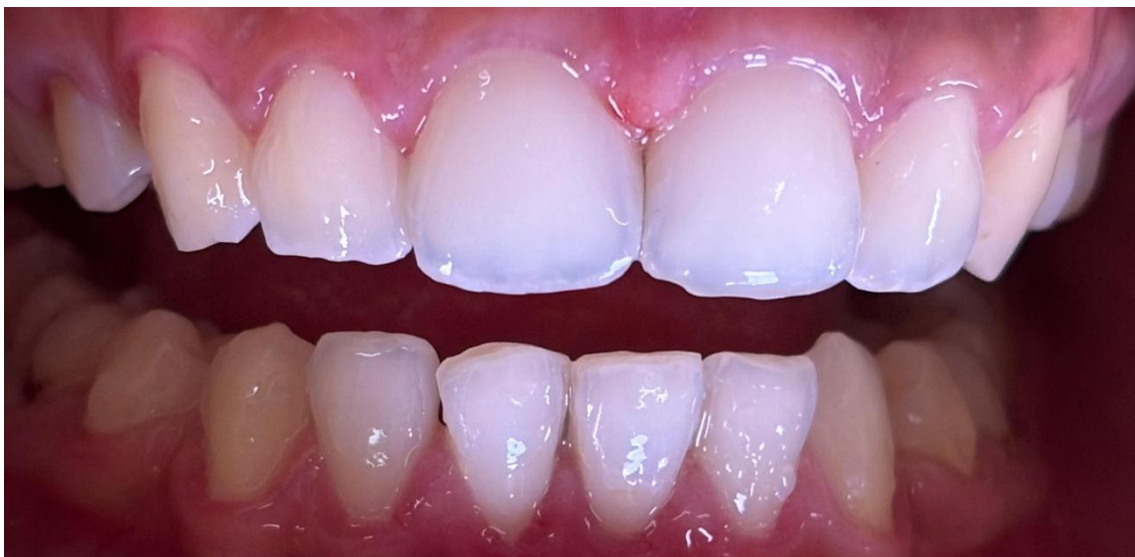

AKSHAYA – 2248/26

DIAGNOSIS – PEG LATERALS ON 22

TREATMENT PLAN – COMPOSITE BUILD UP ON 22

PRE OP



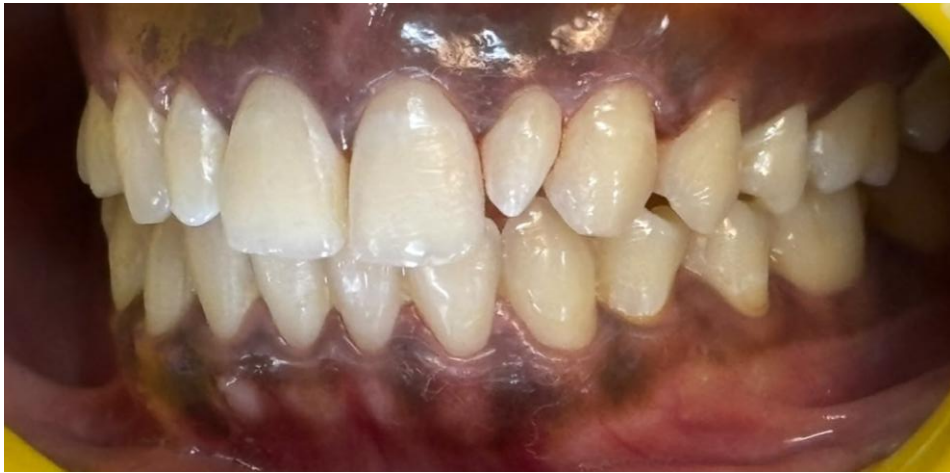

POST OP



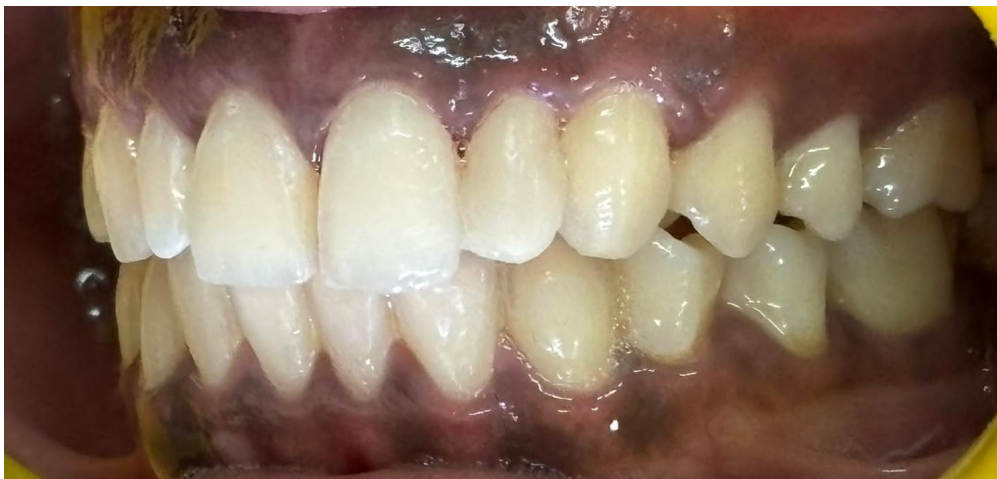

ASHIQIA – 39501/25

DIAGNOSIS - HYPOMINERALISED 12 AND 13

TREATMENT PLAN – COMPOSITE VENEERING ON 12 AND 13

PRE OP



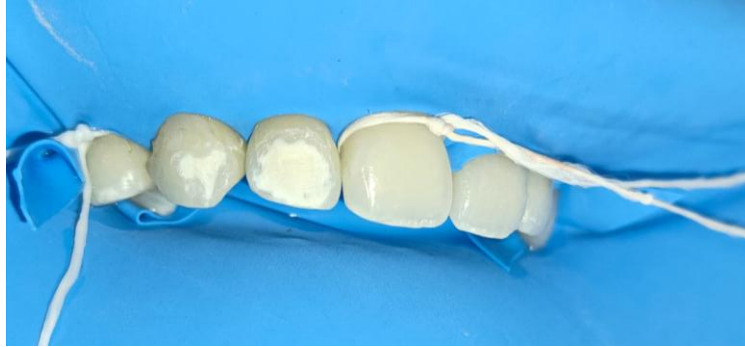

POST OP



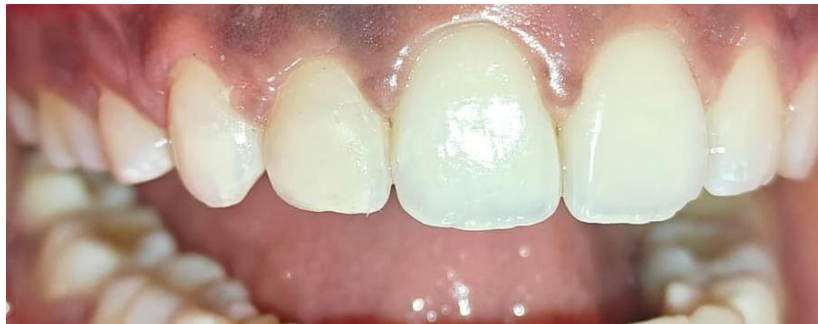

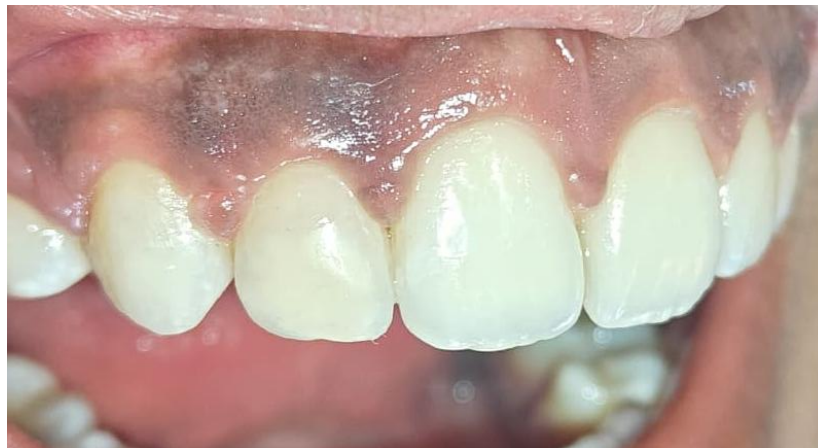

ROHITH – 9558/26

DIAGNOSIS – ELLIS CLASS III FRACTURE

**TREATMENT PLAN – DIRECT PULP CAPPING FOLLOWED BY
COMPOSITE RESTORATION**

PRE OP



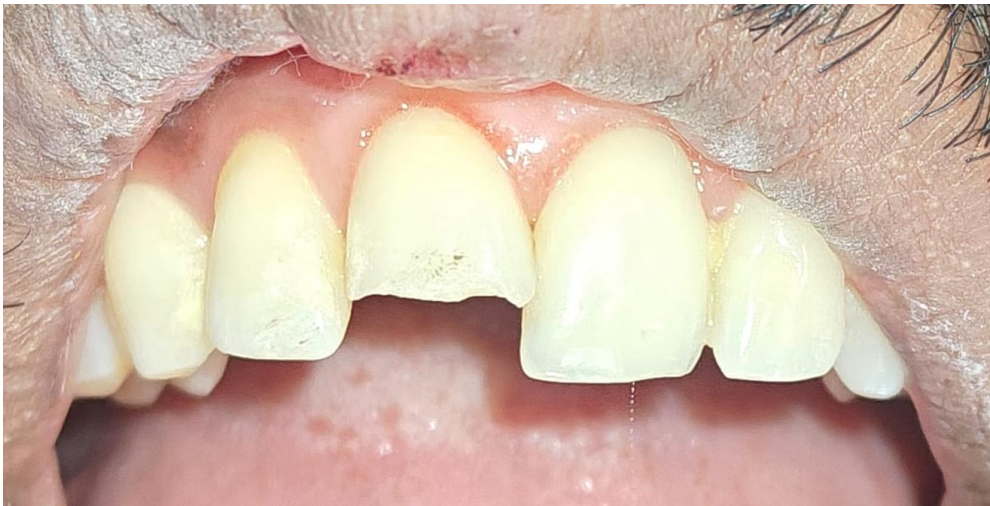

MTA PLACEMENT FOLLOWED BY COMPOSITE

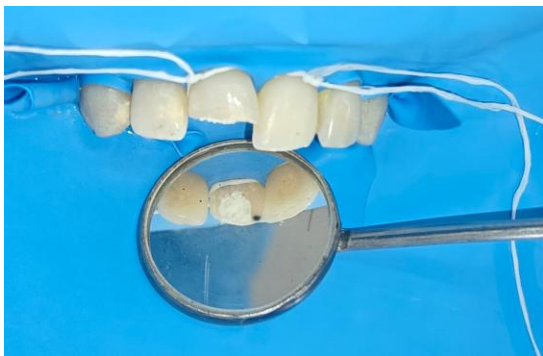

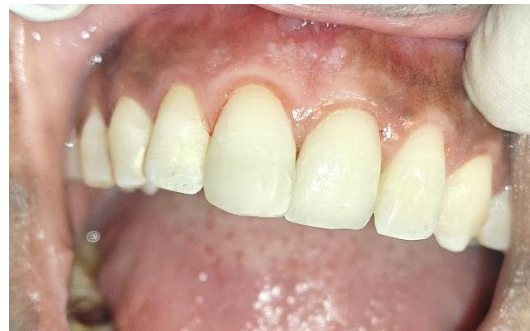

ARJUN S - 24811/23

DIAGNOSIS – DEEP CARIES ON 46

TREATMENT PLAN – DIRECT PULP CAPPING WITH MTA

PRE OP



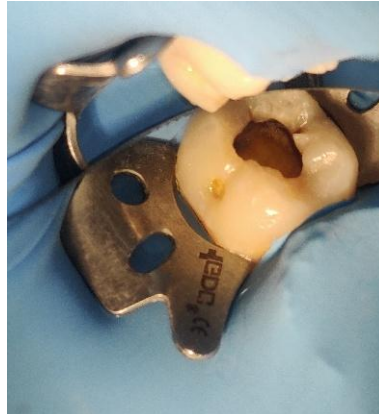

MTA PLACEMENT FOLLOWED BY RESTORATION



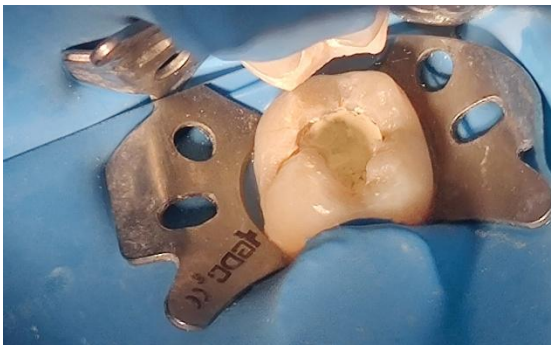

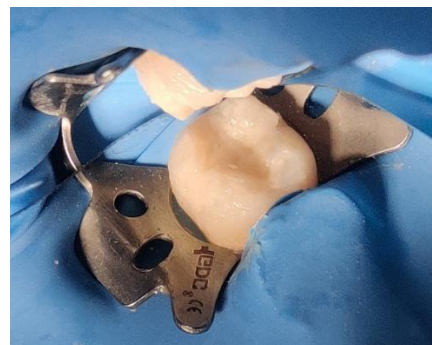

IOPA



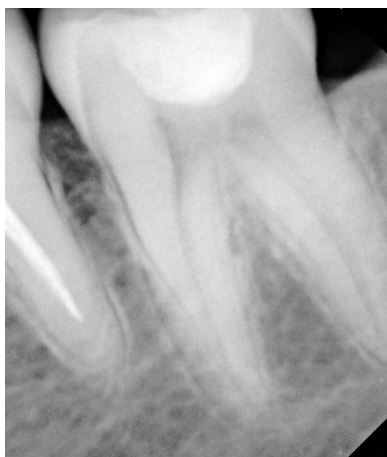

MEHARA – 13060/26

DIAGNOSIS – DEEP PROXIMAL CARIES

TREATMENT PLAN – CLOSED SANDWICH TECHNIQUE

PRE OP



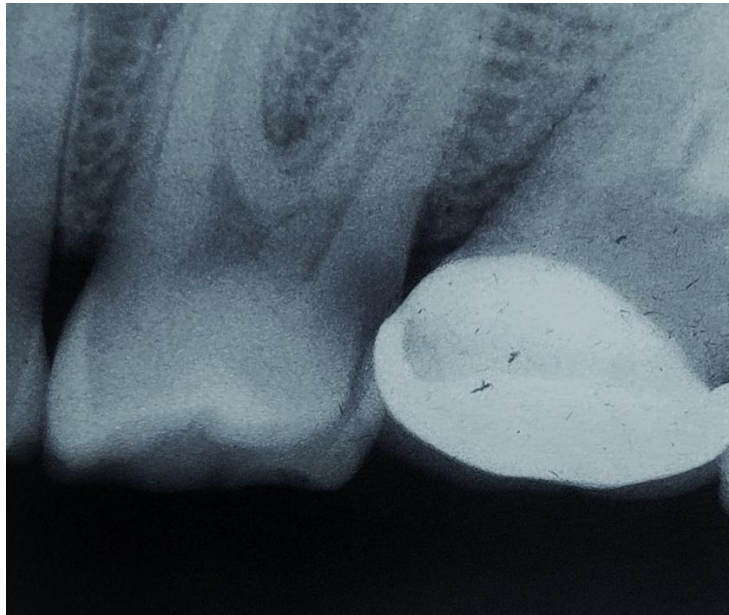

POST OP



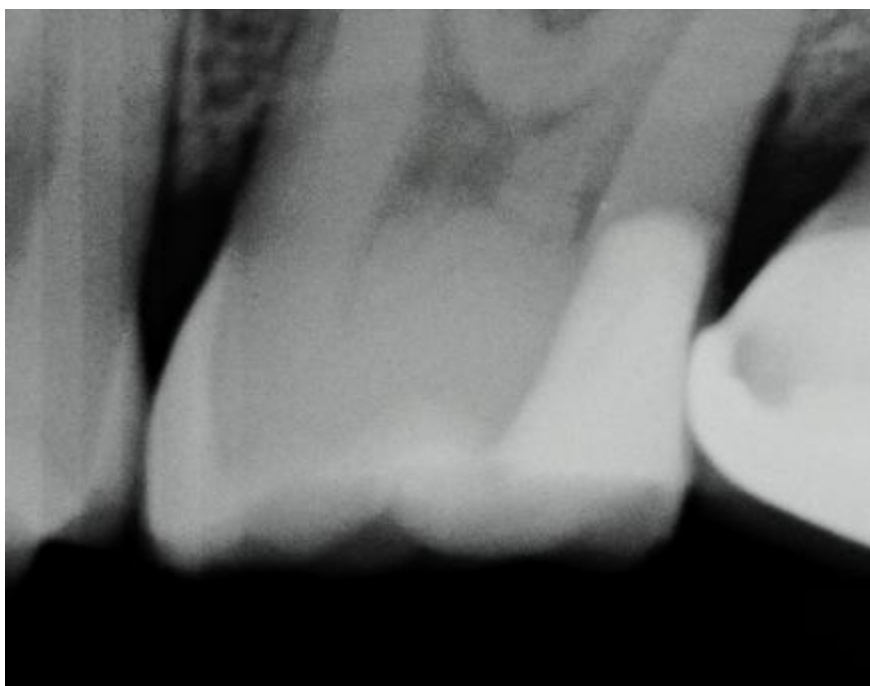

ARJUN S - 24811/23

DIAGNOSIS – ANTERIOR SPACING

TREATMENT PLAN – COMPOSITE VENEERING USING PUTTY INDEX

PRE OP



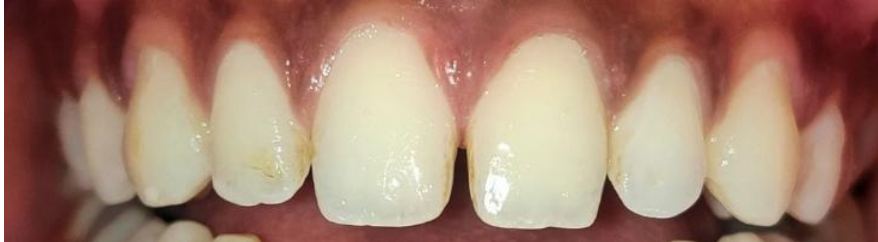

MOCK UP



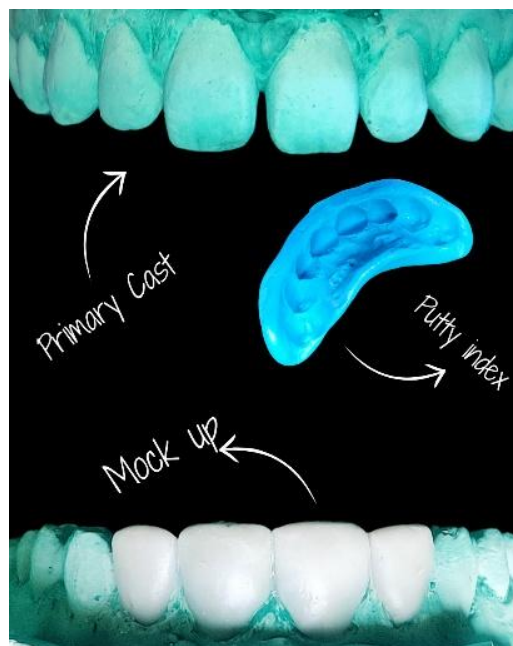

POST OP

